CASE STUDY

An Observed Differential in Cerebral Oxygenation (rSO2 Values) During a Replacement of Ascending Aortic Aneurysm and Aortic Root

Clinical Setting	Adult Complex Cardiovascular Surgery
Location	University Teaching Hospital UK – Department of Cardiothoracic Anesthesia and Surgery
Clinician	Dr. Aamer Ahmed FRCA FESC FACC, Consultant Cardiovascular Anesthesiologist
Masimo Technologies	O3 [®] Regional Oximetry and SedLine [®] Brain Function Monitoring

Case History

A 66-year-old male with several comorbidities - Type II Diabetes, Moderate LV ejection fraction (48%), and mild chronic renal impairment - presented with symptoms of increasing breathlessness. Investigation led to a diagnosis of a dilated aortic root with aortic regurgitation and an ascending aortic aneurysm of 5.1cm that required surgical replacement. As is common in thoracic aortic surgeries, because of changes in cerebral perfusion, regional oximetry and brain function monitoring were used. Masimo's O3 regional oximetry and SedLine brain function monitoring were chosen because both monitors are available in the same platform. At the beginning of anesthesia, O3 was used to record baseline values for cerebral oxygenation (rSO2) before induction.

Clinical Problem

During a replacement of ascending aortic aneurysm and aortic root surgery, normal circulation to the brain is interrupted and antegrade cerebral perfusion instituted, in order to preserve brain perfusion. This involves cardiopulmonary bypass followed by a period of deep hypothermic circulatory arrest (DHCA) whilst the cannulae to the common carotid artery are sited. Once antegrade cerebral perfusion had commenced, Dr. Ahmed used the O3 sensors to enable monitoring of left and right cerebral hemispheres. The left and right channels are usually synchronous and follow similar patterns, which may reflect balanced blood flow between the two sides.

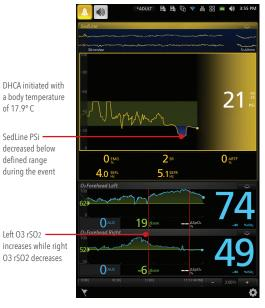

SedLine and O3 Windows on Root®

As the surgery progressed, it was noticed that a wide differential had unexpectedly developed between the left and right O3 rSO2 values. Dr. Ahmed hypothesized that the differential in rSO2 values indicated that under-perfusion was taking place on one side of the brain. It was also noted that the Patient State Index (PSi) decreased at that time.

The rSO2 differential was immediately reported to the surgeon for further investigation. The surgeon inspected the position of the cannula and found that it had not been sited where expected. After rapid repositioning of the cannula, there was an upswing in the low rSO2 value, and the two values returned to normal synchronicity.

Key Takeaway

In this particular case, the Masimo Root with O3 Regional Oximetry was the first monitor to alarm. Dr. Ahmed notes "I find it very useful to be reassured that satisfactory cerebral perfusion is taking place, even if other physiological variables may indicate the same. Given the convenience of having both O3 and SedLine on one monitor, I often use both in my cardiovascular operating room."

Caution: Federal (USA) law restricts this device to sale by or on the order of a physician. See instructions for use for full prescribing information, including indications, contraindications, warnings, and precautions.

Masimo U.S. Tel: 1 877 4 Masimo info-america@masimo.com

Masimo International Tel: +41 32 720 1111 info-international@masimo.com

